

# Fibrin Gel Suspended Autologous Chondrocytes as Cell-based Material for long-term Injection Laryngoplasty

Anna Maria Stefanie Buchberger, MD ; Ramona Nitiu; Melina Pinther; Simone Graf, MD;  
 Daniel Skodacek, MD; Sybille Regn, PhD; Kilian Kreutzer, MD ; Katharina Storck, MD 

**Objectives/Hypothesis:** Injection laryngoplasty of materials for unilateral vocal-fold paralysis has shown various results regarding the long-term stability of the injected material. We evaluated a fibrin-gel based cell suspension with autologous chondrocytes *in-vitro* and *in-vivo* as long-term-stable vocal-fold augmentation material in an animal model.

**Study Design:** This study comprises an *in vitro* cell-culture part as well as an *in vivo* animal study with New Zealand White Rabbits.

**Methods:** In *in-vitro* experiments, auricular chondrocytes harvested from 24 New Zealand White Rabbits cadavers were cultivated in pellet cultures to evaluate cartilage formation for 4 weeks using long-term-stable fibrin gel as carrier. Injectability and injection volume for the laryngoplasty was determined *in-vitro* using harvested cadaveric larynxes. *In-vivo* 24 Rabbits were biopsied for elastic cartilage of the ear and autologous P1 cells were injected lateral of one vocal cord into the paraglottic space suspended in a long-term-stable fibrin gel. Histologic evaluation was performed after 2, 4, 12, and 24 weeks.

**Results:** During 12-week pellet culture, we found extracellular matrix formation and weight-stable cartilage of mature appearance. *In-vivo*, mature cartilage was found in two larynxes (n = 6) at 4 weeks, in four (n = 6) at 12 weeks, and in five (n = 6) at 24 weeks mostly located in the paraglottic space and sometimes with spurs into the vocalis muscle. Surrounding tissue was often infiltrated with inflammatory cells. Material tended to dislocate through the cricothyroid space into the extraglottic surrounding tissue.

**Conclusions:** A cell-based approach with chondrocytes for permanent vocal-fold augmentation has not previously been reported. We have achieved the formation of structurally mature cartilage in the paraglottic space, but this is accompanied by difficulties with dislocated material, deformation of the augmentation, and inflammation.

**Key Words:** Unilateral vocal cord paralysis, injection laryngoplasty, vocal cord augmentation, chondrocytes.

**Level of Evidence:** N/A

*Laryngoscope*, 00:1–9, 2020

## INTRODUCTION

Injection laryngoplasty has been shown to be a valuable treatment option for different pathologies<sup>1</sup> causing glottal insufficiency. Most experience has been gained in

This is an open access article under the terms of the Creative Commons Attribution-NonCommercial-NoDerivs License, which permits use and distribution in any medium, provided the original work is properly cited, the use is non-commercial and no modifications or adaptations are made.

From the Department of Phoniatics and Pedaudiology, Ear-Nose-Throat, Head and Neck Surgery, Klinikum rechts der Isar (A.M.S.B., S.G.), Technical University Munich, Munich, Germany; Department of Ear-Nose-Throat, Head and Neck Surgery (R.N., M.P., D.S., K.S.), Klinikum rechts der Isar, Technical University Munich, Munich, Germany; Helmholtz Zentrum München (S.R.), German Research Center for Environmental Health, Munich, Germany; and the Department of Maxillofacial Surgery (K.K.), University clinic of the Charité Berlin, Berlin, Germany.

Additional supporting information may be found in the online version of this article.

Editor's Note: This Manuscript was accepted for publication on November 18, 2020

Kilian Kreutzer and Katharina Storck are contributed equally to the work.

Grant: Bavarian Research Foundation (Bayerische Forschungsförderung) AZ-930-10.

The authors have no other funding, financial relationships, or conflicts of interest to disclose.

Send correspondence to Anna-Maria Buchberger, MD, Department of Phoniatics and Pedaudiology, Ear-Nose-Throat, Head and Neck Surgery Department, Klinikum rechts der Isar, Technical university of Munich, Ismaninger Str. 22, 81675 Munich, Germany. E-mail: maria.buchberger@tum.de

DOI: 10.1002/lary.29300

the field of vocal fold augmentation for unilateral vocal fold paralysis, with the first injection being reported in 1911.<sup>2</sup>

Vocal fold paralysis with its diverse etiologies<sup>3–5</sup> can present as partial or complete immobility of the vocal fold with (partial) damage to the recurrent laryngeal nerve.<sup>6–8</sup> Therapeutic options are voice therapy,<sup>4</sup> phonosurgery, or combinations thereof. The aim of surgical treatment is to shift the paralyzed vocal fold closer to the midline enabling glottal closure during phonation.<sup>8</sup> To achieve midline contact, two surgical therapy options exist: transcutaneous laryngeal framework surgery, which pushes the paralyzed vocal fold to the glottal midline (medialization thyroplasty), and endoscopic augmentation of the paralyzed vocal cord, which involves injecting various materials into the vocal folds (injection laryngoplasty, undertaken at the doctor's office under local anesthesia or during intubation narcosis).<sup>8,9</sup> For temporary vocal cord relining recommended materials in clinical use are hyaluronic acid<sup>10–12</sup>, calcium hydroxyapatite,<sup>13</sup> or collagen.<sup>14</sup> Unilateral paralysis for more than 12 months usually persists. In cases of persistent permanent glottal insufficiency, more permanent and less absorbable materials such as autologous fat<sup>15,16</sup> or a thyroplasty are preferred treatments<sup>5,17</sup> to spare the patient recurrent interventions every few months. Compared with thyroplasty, injection laryngoplasty is a fast and relatively low-risk intervention, but its durability is affected by the major deficit of all the injectable

materials presently in use, namely their physical resorption over time.<sup>18–20</sup>

The aim of this study was to evaluate a cell-based approach with autologous auricular chondrocytes suspended within long-term-stable fibrin gel as a possibly durable material for injection laryngoplasty.

## MATERIALS AND METHODS

All experiments were performed in the laboratory and animal facilities of the Klinikum rechts der Isar, Technical University of Munich according to the relevant animal protection act guidelines and a license was granted by the Bavarian governments' ethical committee (55.2–1-54-2531-92-10) for 24 New Zealand White rabbits. All animals were kept in isolation for the duration of the experiment and were given food and water ad libitum.

Prior to the cell-based injection laryngoplasty in this rabbit model, the injection volume and the cell number per 0.1 ml injection volume were established *in vitro* to guarantee an optimal experimental set up and to allow comparisons of *in vitro* cartilage formation and *in vivo* results.

### *In Vitro* Evaluation of Cartilage Formation

Fresh cadavers of New Zealand White Rabbits from the animal facility were biopsied for elastic auricular cartilage of the ear (surgically removing any remaining perichondrium), and larynxes were harvested. Chondrocytes were isolated following standard protocol (see below), expanded in monolayer culture, and evaluated for cartilage formation in pellet culture using a long-term-stable fibrin-thrombin solution as carrier gel. In addition, injectability (passage of the mixture through the cannula) and injection volumes of the chondrocyte-thrombin-fibrin mix were tested on cadaveric larynxes to optimize the laryngoplasty procedure for the *in vivo* experiments.

### Cell Isolation and Monolayer Cell Culture

A total of 2 cm<sup>2</sup> auricular cartilage biopsies were harvested from fresh cadavers for *in vitro* experiments or autologously for injection purposes *in vivo* in a sterile manner. A standard protocol for chondrocyte isolation was followed.<sup>21</sup> Detailed protocols can be found in the Supporting information.

### Fibrin - Thrombin Solution

Fibrin (Sigma) was dissolved in Trasylol [Aprotinin Solution (Sigma) 1 mg/ml in 0.9% NaCl (Braun)] 100 mg/ml. Thrombin (from human plasma, Sigma) was dissolved in 100 ml thrombin buffer (20 mM CaCl Solution, Pharmacy MRI) with 5 U/ml buffer. Both components were mixed 1:1.

### *In Vitro* Pellet Culture

Pellet culture was performed with P1 cells after one passage by using the fibrin-thrombin gel as a matrix. 2.5 x 10<sup>6</sup> cells were centrifuged to form a pellet in a microcentrifuge (MZ001.SP, Kisker Biotech) for 30 seconds and dispersed in 50 µl thrombin solution. This mix was pipetted into 8 mm x 8 mm sterile glass rings (Cloning-Zylinder, Hilgenberg) and mixed with 50 µl fibrin solution. After a 45-minute incubation, the glass rings were detached, and the constructs were cultivated in six-well plates under standard conditions for 0, 7, 14, 21, and 28 days (n = 8).

### Death-Life Assay

Vitality in pellet cultures was evaluated weekly with a propidium iodide (PI, Sigma-Aldrich) and fluorescein diacetate

(FDA, Sigma-Aldrich) stain. PI was dissolved in water at 1 mg/ml and FDA in acetone at 25 mg/ml (Pharmacy, MRI). Aliquots of 500 µl of each solution were combined and diluted with 39 ml Phosphate Buffered Saline (PBS) and pellets were incubated in this mixture for 30 seconds in the dark. Afterward, the construct was evaluated under the fluorescence microscope using UV-light. In the vital cell, FDA is incorporated, and the cells appear green. Necrotic cells stain fluorescent red with PI.

### Quantification of Glycosaminoglycan Content

For the pellet culture as well as the native cartilage a 1,9-Dimethyl-Methylene Blue zinc chloride double salt (DMMB) assay was performed after papain digestion (45.2 mg/ml, Worthington) for 16 hour at 60°C. Glycosaminoglycan content (GAG) was quantified by photometric analysis after the addition of 1,9-dimethylmethylene blue solution (Pharmacy, MRI) to a standard chondroitin sulfate solution (Pharmacy, MRI) with linear regression.

### DNA Quantification

DNA quantification of the pellet culture as well as the native cartilage was performed with the Hoechst 33258 Assay as previously published.<sup>22</sup>

### Animal Model

A total of 20 male and four female New Zealand White rabbits (2500 g weight) were biopsied for auricular cartilage under narcosis with propofol and a local anesthetic gel. The biopsy region was 1 x 2 cm in size, and the cartilage was harvested after separation of the overlying skin and perichondrium, which was carefully lifted and separated from the cartilage and left in situ. This step is crucial to avoid contamination of the biopsied cartilage sample with perichondrial cells. After harvest, the defect was sutured with 5–0 ethilon, and sutures were removed during the second surgery to spare the animal any additional stress. After 14 days in monolayer culture, P1 cells were subsequently injected into the paraglottic space of one vocal fold. For the injection, as for the pellet culture, we used P1 cells at a concentration of 2.5 x 10<sup>6</sup> cells per 100 µl fibrin/thrombin solution and a volume of 200 µl by using a custom-designed holding device for a neonatal laryngoscope (Storz 8576 E Size 1), a 30° extra thin rigid endoscope (Ø 2.7 mm, 18 cm length, Eickenmeyer), and insulin syringes attached to an angled tonsil canule (90°, Eisenhut) (Fig. 1).

Both surgeries were performed under general anesthesia without intubation, but sufficient self-ventilation by using a combined approach involving premedication with Metamizol (Novalgine<sup>®</sup>, 175 mg/animal) orally, followed by the initiation of narcosis with Propofol (Fresenius Kabi 1%, 8–15 mg/kg, i.v.), and then an anesthetic combination of S-Ketamine (17 mg/kg, i.m.) and Medetomidine (Domitor<sup>®</sup>, 0.25 mg/kg, i.m.) injected into the quadriceps muscle. The antagonizing step with Atipamezol (Antisedan<sup>®</sup>, 1.25 mg/kg, s.c.) was performed no earlier than 30 minutes after the intramuscular injection. In addition, during the injection laryngoplasty, the local anesthetic Xylocain (Astra Zeneca) was used as a spray.

Postoperatively, all animals were checked multiple times a day and treated with Meloxicam (Metacam<sup>®</sup>, 0.1–0.2 mg/kg, p.o.) for 3 days and with Enrofloxacin (Baytril<sup>®</sup>, 7.5 mg/kg, p.o.)

At the end of the experiment, at 2, 4, 12, or 24 weeks after laryngoplasty, the animals were killed under i.v. Propofol narcosis with Pentobarbital-Natrium (Narcoren<sup>®</sup>, 100 mg/kg, i.v.). Larynxes were harvested and fixed in formalin for subsequent histological evaluation.

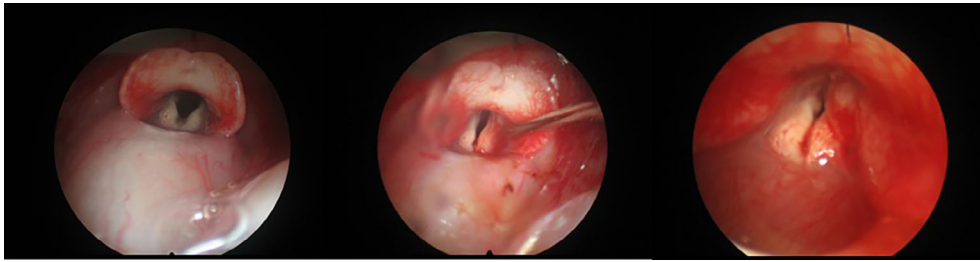

Fig. 1. View through the 30° rigid endoscope. Visualization of the Larynx, Injection of the chondrocyte-fibrin-thrombin mixture with a 90° angled cannula, and post-augmentation control. [Color figure can be viewed in the online issue, which is available at [www.laryngoscope.com](http://www.laryngoscope.com).]

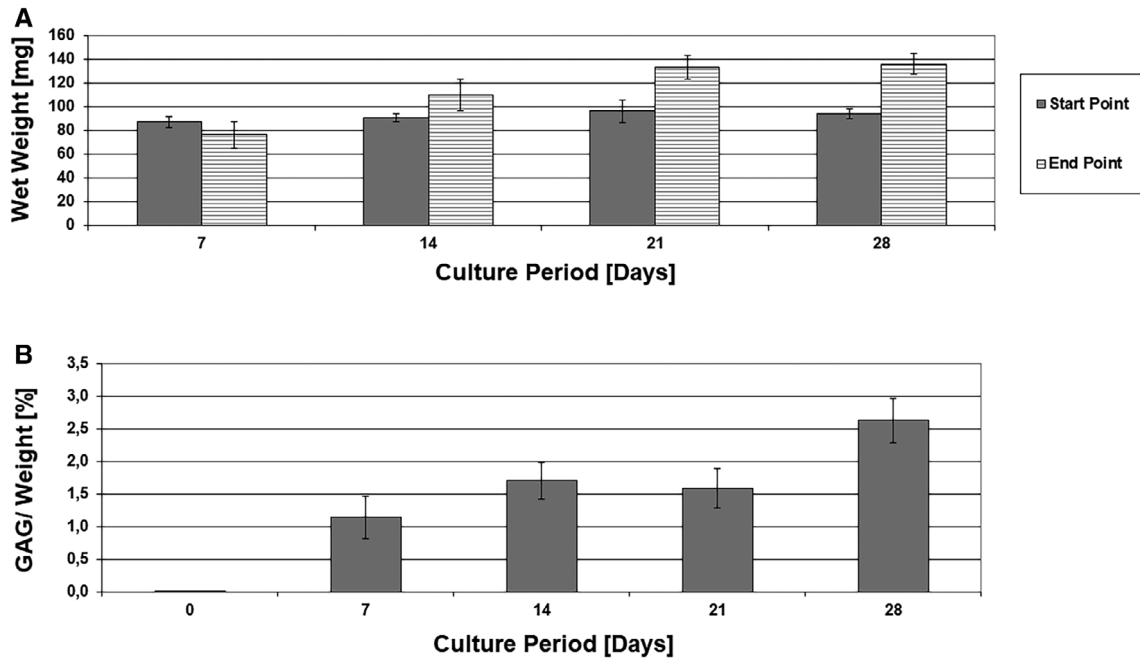

Fig. 2. A, Wet Weight for Pellet Culture with significant weight gain for distinct time points of 3-D culture. Median Weight at Starting Point:  $91.85 \pm 6.22$  mg, Day 7:  $76.25 \pm 11.26$ , Day 14:  $109.87 \pm 13.02$  mg, Day 21:  $132.98 \pm 10.12$  mg, Day 28:  $136.02 \pm 8.50$  mg. Empty Control constructs showed no overall weight changes (data not shown).  $n = 6$ . B, Increase in the GAG Content of the Pellet Culture in Relation to the Weight Gain for distinct Time Points of 3-D Culture. On Day 0 the baseline signal of the fibrin-thrombin gel was evaluated ( $0.11 \pm 0.02$   $\mu\text{g}/\text{mg}$ ). An empty control construct without cells served to correct the baseline weight for the weekly harvest and was subtracted from the weight. Already on day 7 a GAG-content of  $11.41 \pm 3.27$   $\mu\text{g}/\text{mg}$  was found. Almost as a linear trend, day 14 showed  $17.00 \pm 2.84$   $\mu\text{g}/\text{mg}$  and day 28 peaked with  $26.25 \pm 3.39$   $\mu\text{g}/\text{mg}$ . Only on day 21, we found comparable values to day 14 with  $15.84 \pm 3.02$   $\mu\text{g}/\text{mg}$ .  $n = 6$ .

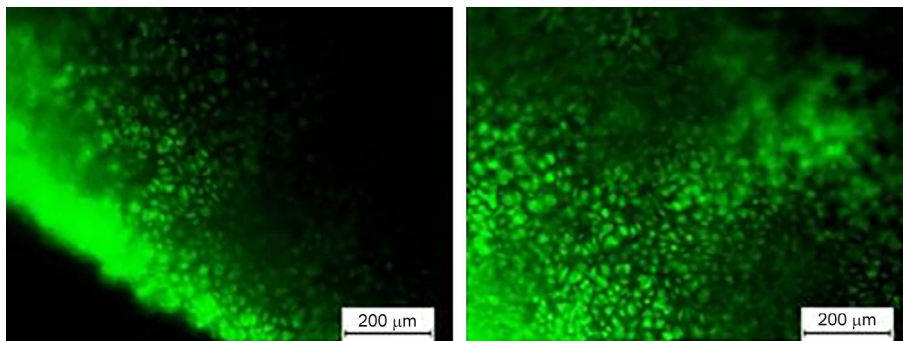

Fig. 3. Viability (PI-FDA Stain) within the 3-D Pellet Construct throughout the culture period (exemplary picture of Day 21). Life cells fluorescent in green (FDA, intracellular) and dead cells red (PI). Left picture shows the edge of the pellet, right picture the center area. Magnification 100x. [Color figure can be viewed in the online issue, which is available at [www.laryngoscope.com](http://www.laryngoscope.com).]

Fig. 4. GAG/DNA Content as Sign for the Quality of the Pellet on Day 28 compared to Native Cartilage Native cartilage had a median content of 263.40 GAG/DNA (91.26–477.58) while the median content was 275.00 GAG/DNA (232.06–318.17) for the pellet. n = 6.

### Histology for *in vitro* and *in vivo* experiments

Pellet cultures were harvested, fixed for 24 h in 3.7% formalin (Pharmacy, MRI), and dehydrated. Native cartilage and larynxes

were decalcified for 1 to 7 days with 20% ethylenediaminetetraacetic acid-solution (Pharmacy, MRI) and dehydrated. Afterward, the tissue was embedded in 60°C paraffin (100% Roti-Plast, Carl Roth) and subsequently cut at a thickness of 7 µm.

Hematoxylin–Eosin staining and cartilage specific Safranin-O and Alcian Blue staining visualizing the GAG-content were performed in a standardized manner, as previously published.<sup>23</sup> Elastica van Giesen staining was performed to evaluate the content of elastic fibrils, following standard protocols.<sup>24</sup>

## RESULTS

### Pellet Culture

A total of 40 pellet constructs with  $2.5 \cdot 10^6$  chondrocytes per 0.1 ml Fibrin-Thrombin gel were harvested at 0, 7, 14, 21, and 28 days for further analysis. Wet weight showed a significant gain over the culture period as shown in Figure 2A with a significant increase in GAG/weight content (Fig. 2B) and a stable vitality within the constructs (Fig. 3) over the time of culture with no significant changes in DNA content (data not shown). Cell number calculated based on DNA content was below the

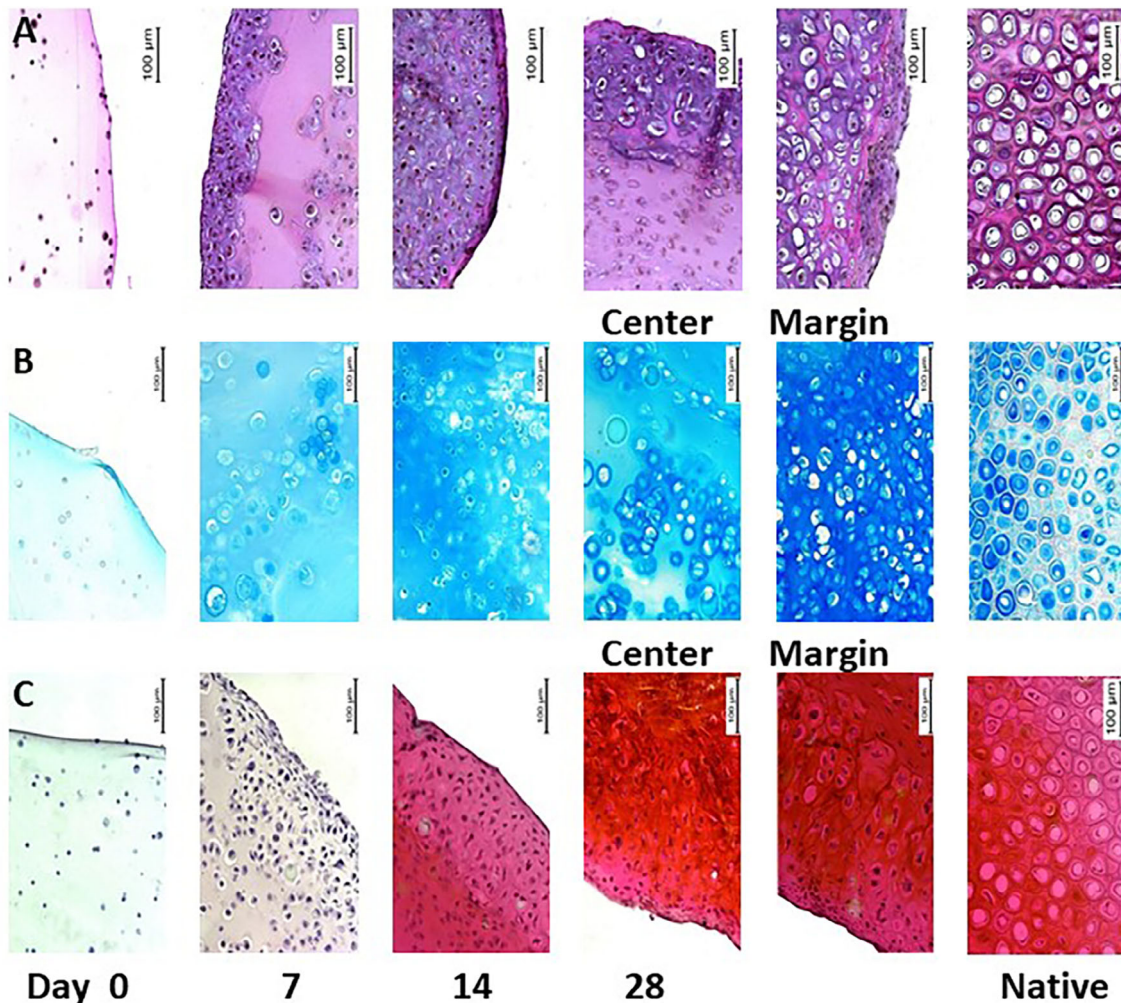

Fig. 5. Pellet Structure and extracellular Matrix in A, Elastica van Giesson B, Alcian Blue Stain C, Safranin-O stain at different time points compared to native auricular cartilage of a New Zealand White Rabbit. [Color figure can be viewed in the online issue, which is available at [www.laryngoscope.com](http://www.laryngoscope.com).]

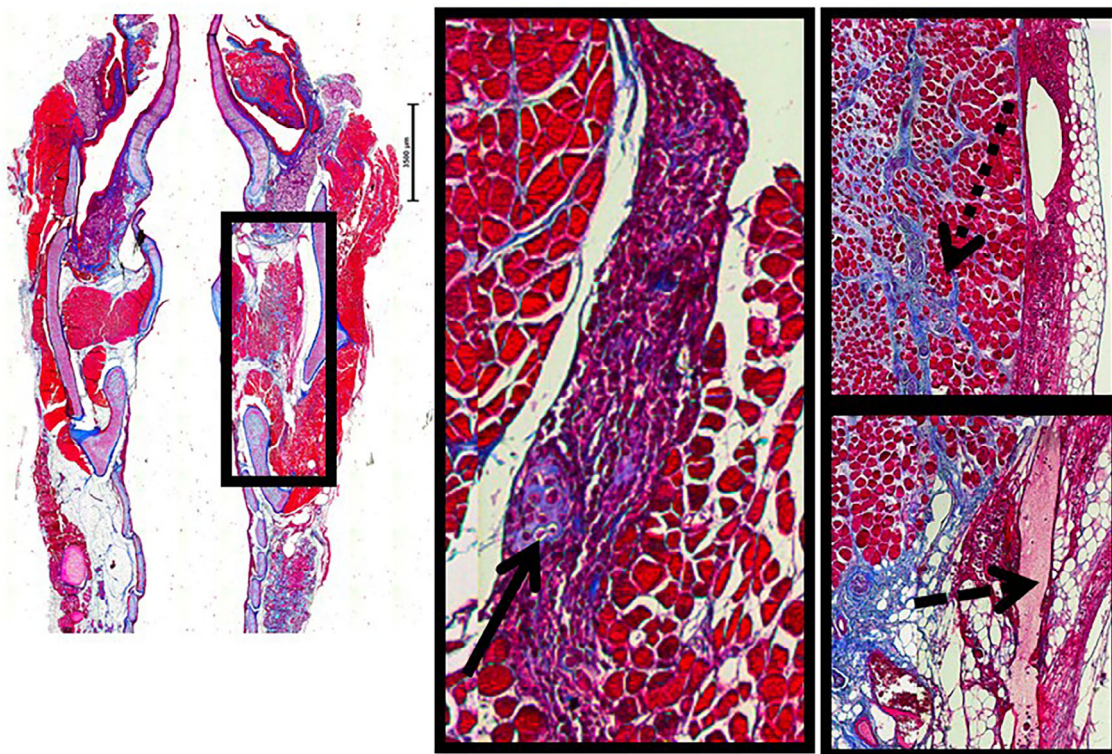

Fig. 6. Inflammatory Processes, first Signs of Cartilage Formation and Fibrotic Changes 2 weeks after injection laryngoplasty. Black box indicated the injected side; full arrow shows new formation of cartilage within fibrous changes, dotted arrow indicates fibrous changes within the vocalis muscles and lined arrow remaining fibrin-thrombin gel. [Color figure can be viewed in the online issue, which is available at [www.laryngoscope.com](http://www.laryngoscope.com).]

initial injected value at all time points. From the  $2.5 \times 10^6$  injected cells,  $1.6 \pm 0.25 \times 10^6$  were measured at time point "0," directly after pellet formation. Following an initial decrease in cell number on day 7 to  $1.3 \pm 0.19 \times 10^6$ , we found an increased number of  $1.8 \pm 0.24 \times 10^6$  on day 14. This number stayed constant on day 21 ( $1.8 \pm 0.3 \times 10^6$ ) and day 28 ( $1.7 \pm 0.32 \times 10^6$ ).

After 4 weeks of pellet culture, satisfactory extracellular matrix was found, comparable with the native cartilage (Fig. 4) concerning the GAG/DNA content and as demonstrated by Alcian Blue and Safranin-O stains (Fig. 5). An increased color intensity in the Alcian Blue and Safranin-O stains correlates with the glycosaminoglycan and proteoglycan content of the constructs and demonstrates the increasing content and extracellular matrix deposition of the neo-cartilage in the pellets compared to the native cartilage biopsy, although cells tended to migrate toward the edges because of the nutrition gradient (Fig. 5). The long-term-stable fibrin-gel lasted for at least 4 weeks. Thus, the material and cell concentration showed promising results for an *in vivo* approach.

### Animal Model

Four animals had to be excluded from this study because of spontaneous hip dislocation, a false pregnancy, an unclear bowel infection with bowel obstruction, and one adverse event during augmentation attributable to a

vagal-triggered reflex bradycardia with asystole and unsuccessful resuscitation. In all these cases, standard veterinarian treatment was provided.

In the remaining animals, mature cartilage was found in none of three animals at 2 weeks. Only traces of new cartilage formation were discerned in this group, and mainly inflammatory processes were observed together with leucocyte infiltration and fibrous tissue changes, plus remaining traces of the fibrin-thrombin gel. Material seemed to partly dislocate outside of the paraglottic space through the cricothyroid space. The inflammatory processes partly included the vocalis muscle (Fig. 6).

In 40% (two of five) of the 4-week larynxes, 66% (four of six) of the 12-week larynxes, and ~80% (five of six) of the 24-week larynxes, cartilage formation was, however, observed was mostly located in the paraglottic space, along the thyroid cartilage, and sometimes with spurs into the vocalis muscle (Fig. 7). The surrounding tissue was often still infiltrated with inflammatory cells but to a much lesser extend as in the 2-week group. Material tended to dislocate through the cricothyroid space into the extraglottic surrounding tissue, extruding via the laryngeal box (Fig. 8). Because of the irregular shapes of the newly formed cartilage and the location next to the thyroid cartilage, volume measurements were not possible, and results between the animals were not easily comparable (Fig. 7). Compared with the pellet culture,

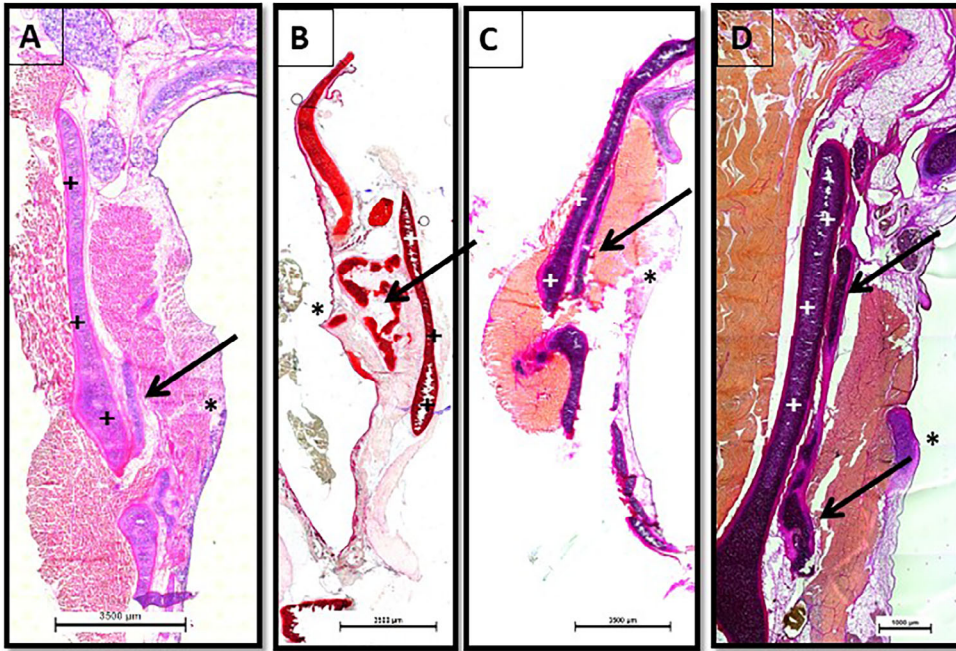

Fig. 7. Cartilage Formation after A, 4 weeks; B, 12 weeks; and C and D, 24 weeks. \* = Vocal Fold; + = Thyroid Cartilage. [Color figure can be viewed in the online issue, which is available at [www.laryngoscope.com](http://www.laryngoscope.com).]

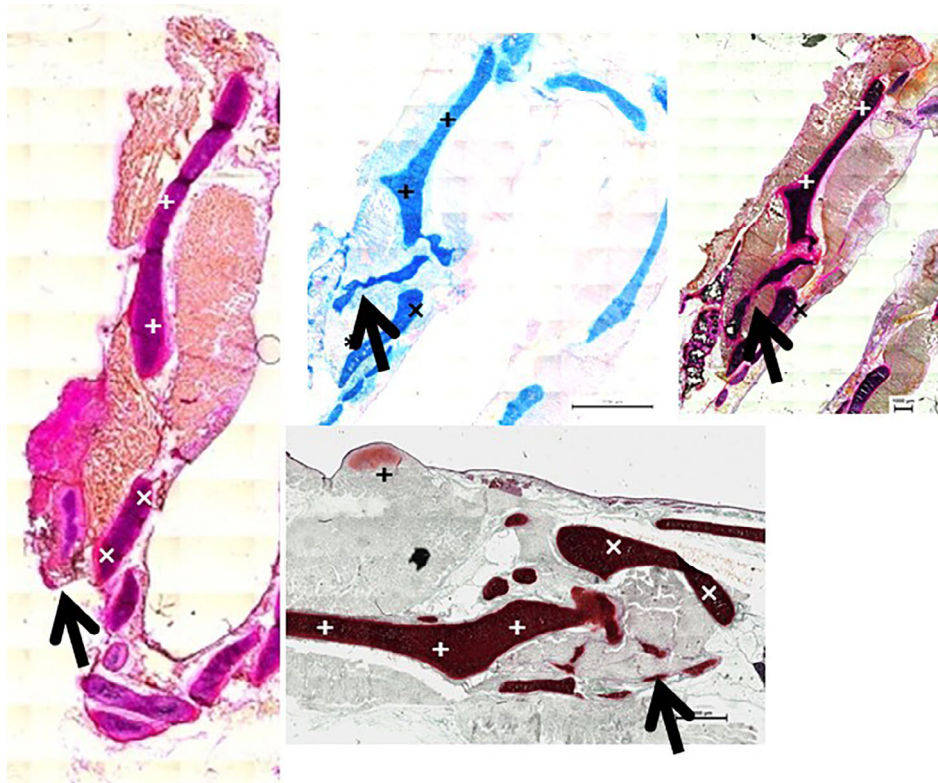

Fig. 8. Cartilage Extrusion through the Cricothyroid Space outside of the laryngeal box, surrounded by fibrous tissue. Cartilage formation also appears patchy and discontinuous (→). \* = Vocal Fold; + = Thyroid Cartilage; x = Cricoid Cartilage. [Color figure can be viewed in the online issue, which is available at [www.laryngoscope.com](http://www.laryngoscope.com).]

however, cartilage formation appeared to emerge much later *in vivo* and to a lesser extent.

## DISCUSSION

Injection laryngoplasty is one of the therapy options for acute and chronic vocal fold paresis and paralysis causing a glottal insufficiency increasingly performed in outpatient settings under local anesthesia or full narcosis.<sup>9</sup> Multiple injectable materials, each one having its own advantages and disadvantages, have been employed.<sup>19</sup> Hyaluronic acid has so far been the most frequently used material. Its easy injectability and good biocompatibility, plus its favorable biomechanical properties regarding vocal fold oscillation have often been promulgated.<sup>20</sup> One great disadvantage is its degradability within only a few months and thus short-term nature of its augmentation. For this reason, hydroxyapatite has been introduced for vocal cord injection and is increasingly used.<sup>25</sup> Although its better durability and volume stability, often for a few years, is favorable for persistent vocal fold paralysis with a glottic gap, several adverse reports of foreign body reactions and granuloma formation,<sup>26,27</sup> and even implant migration together with dislocation of the material<sup>28</sup> and an unfavorable biomechanical aspect attributable to the stiffness of the material regarding phonation<sup>29</sup> have appeared in the literature. One material that was thought to combine favorable biomaterial and biomechanical characteristics and endurance properties was autologous fat. However, to date, the outcome has been quite variable with respect to long-term volume stability.<sup>18,30,31</sup> Autologous fascia was also introduced in the 1990s but it has not become widely established despite long-term results seeming to show promise. This might be attributable to the increased effort in processing the harvested fascia or fear of donor-site morbidity.<sup>32</sup> A new material recently invented with the intention of use in vocal fold augmentation is a silk-protein microparticle-based filler. This novel material has provided favorable results in *in vitro* studies and *in vivo* in a canine model.<sup>28,33</sup> Its long-term volume and form stability, plus its biomechanical properties *in vivo*, have yet to be tested, with inflammation representing a possible problem.<sup>28</sup> Minced cartilage has also been introduced as an option for long-term augmentation, but the authors have also found foreign body reaction and degradability on its use.<sup>34</sup>

To our knowledge, an autologous chondrocyte cell-based approach to injection laryngoplasty for vocal fold augmentation *in vivo* in an animal model has not yet been published. We hypothesized that an approach to an injection-based long-term vocal fold medialization approach using chondrocytes with their capability to form a stable extracellular matrix might become an alternative to the laryngeal framework technique.

The elastic ear cartilage is a suitable donor site for chondrocytes because of its large availability and its ease of harvest under local anesthesia.<sup>35</sup> Furthermore, the use of autologous cells should prevent foreign body reaction and possible inflammation. There is a vast amount of literature about autologous chondrocyte transplantation in the field of orthopedic surgery and joint repair,<sup>36–38</sup> which is already in clinical use and additionally supports this

assumption. For the autologous chondrocyte transplantation usually, primary or passaged chondrocytes are injected into a cartilage defect using a carrier gel.<sup>36–38</sup> Since dedifferentiation of chondrocytes during monolayer passage occurs early in culture and redifferentiation to the status of the primary cell is still often not achieved, passage number should be kept to minimum.<sup>39</sup> Thus, a balance between passage number to gain a certain cell number needed for the injection and the defect size of the harvest site has to be established. In addition, since chondrocytes are a tissue of little cell–cell contact and great amounts of extracellular matrix, usually a carrier gel is used for redifferentiation purposes serving as 3-D matrices<sup>39</sup> or for an injection. As for the carrier gel in this experimental set-up the choice of a fibrin-thrombin mixture was for two reasons. For one, this material could in the future be gained autologous from the patient when the cartilage biopsy is taken, thus providing a purely autologous approach. This would reduce the risk of allergic reactions f.e. to collagen or hyaluronic acid, which have been reported before<sup>40–42</sup> or prevent foreign body reactions as reported about hydroxyapatite.<sup>43,44</sup> Second, the material had proven to provide the chondrocytes a favorable, mid-term stable matrix with a balanced absorption/ degradation versus replacement with deposition of extracellular matrix.<sup>45,46</sup> Plus, it is injectable for a short period of time when freshly mixed together.

Our *ex vivo* experiments using chondrocytes after one passage and a fibrin-thrombin mix as 3-D matrix produced satisfying results regarding cell number, cartilage formation, and volume stability over 4 weeks. Using P1 cells we kept dedifferentiation during monolayer expansion to a minimum while also considering the defect size of the harvest site with pellet culture. Even though the cell and matrix distribution tended to display a nutrient gradient, as has previously been described by other authors<sup>45,47,48</sup> the histologic analysis showed mature cartilage formation without any signs of cell contamination by other cell types (i.e., cells of the perichondrium, which had been surgically removed prior to processing the cartilage biopsy). Based on these encouraging *ex vivo* findings, we transferred the experiment to an *in vivo* setting.

In concerns to its viscoelasticity autologous chondrocytes had previously been shown to be a promising material by one of the authors in a porcine cadaver study.<sup>48</sup> Although we did find neo-cartilage formation of mature cartilage *in vivo* after 4, 12, and 24 weeks we can neither make a statement regarding the volume stability nor predict the form, volume, and localization of any neo-cartilage formed.

With regard to their biomechanical properties, chondrocytes within a fibrin-thrombin gel have been favorably evaluated in a porcine cadaver larynx model<sup>48</sup> studied by using a plate rheometer. Plate rheometers have commonly been used to evaluate injectable material with regard to the biomechanical property of viscoelasticity.<sup>48–51</sup> The results obtained are, however, controversial from an engineering perspective, since the plate rheometer was employed in determinations made on mixed tissues, whereas it was designed for pure materials, and thus, a linear skin rheometer would be the

more favorable method of analysis. We need to evaluate whether these properties persist after cartilage formation and the deposition of extracellular matrix by the chondrocytes. Minced cartilage has nevertheless been positively tested previously on patients<sup>35</sup> but showed resorptive processes and degradation of the injected minced cartilage pieces,<sup>52,53</sup> which makes *in vivo de-novo* cartilage formation an interesting option for long-term-stable augmentation.

One surprising histological finding was the accompanying inflammation process that we found. This was comparable to that observed by Cakmak et al., who reported accompanying foreign-body and inflammation processes in the neocartilage formed by chondrocytes of various origins and fibrin glue of various concentrations injected into various locations in a model based on New Zealand White rabbits.<sup>54</sup> Moon et al. used polyacrylamide hydrogel, calcium hydroxyapatite, or a hyaluronic acid derivate for vocal cord augmentation in New Zealand White rabbits, and also experienced inflammatory processes for all materials tested.<sup>55</sup> Lee et al. reported empty lacuna and inflammation processes in a canine model using minced autologous cartilage for vocal fold augmentation.<sup>34,52,53</sup> Through these inflammatory processes leading to increased resorption, especially in the rabbit model, the problem of volume stability seems to be unsolved for most injected materials.<sup>56–58</sup> In our experiment, inflammation might have been triggered by the non-autologous fibrin-thrombin gel, but it could also have been the injection into the sensitive vocal fold system itself, as inflammation has been experienced by other authors with diverse materials.<sup>53,56–58</sup> These inflammatory reactions indicate that new and different injectables, maybe containing locally active anti-inflammatory agents need to be sought as a substrate for the chondrocytes. Since the inflammatory processes observed decreased between week two and four substantially, we concluded that the lack of remaining fibrin-thrombin mix in the 4 weeks larynxes (while the pellet culture was volume stable for 4 weeks) might be owed to the inflammation caused either by the carrier or the injection itself.

One more unfavorable finding was the diversity of shapes of the neo-cartilage formation we found. In many cases, the neo-cartilage almost mimicked the thyroid cartilage, nearly forming a second layer to it. Since this has been observed by other authors too, working with diverse injectables with this animal model,<sup>58,59</sup> regardless of using a vocal fold palsy-model or not, this might be owed to the injection site (lateral vs. medial of the vocalis muscle) or the (lack of) rigidity of the injected material as well as the volume we injected. We chose a 200 µl injection volume since we had successfully previously evaluated it on cadaver larynxes and it was set to allow us to visualize a discrete medialization of the injected vocal fold as an immediate visible control, at the same time minimize swelling or reduction of the glottis gap diameter, which might cause respiratory difficulties and still provide a sufficient enough volume for histologic evaluation. Besides unfavorable slim shapes of neo-cartilage we also experienced material extrusion through the cricothyroid space. Both findings might be owed to the lateral injection site

but also to excess volume or excess pressure applied during the injection. Mau et al. reported that particularly laterally placed boluses extruded through the cricothyroid space in their cadaver studies on human larynxes.<sup>60,61</sup> One other explanation might be of a technical nature: because of the minute dimensions of the rabbit larynx (7 mm diameter), the tolerance for the correct positioning of the needle was very small. In addition, excess pressure might have had to be applied in order to inject the material,<sup>62</sup> thus leading to the above shown extrusion material and neo-cartilage formation outside the laryngeal box.

In the future, we consider working with a larger animal model to reduce technical difficulties such as extrusion of the injected material due to excess pressure or spacious limitations. We plan on using an autologous fibrin-thrombin gel for the autologous chondrocytes as opposed to the non-autologous one used in this work, possibly adding additional anti-inflammatory agents to minimize inflammatory processes. Localization of the injected material and its volume stability could then be re-evaluated, possibly using micro-CT imaging at various time points. Viscoelasticity can, as far as we know, only be evaluated *ex vivo* by using a high-speed camera and a complex *ex vivo* set up with air flow through the larynx. An *in vivo* experimental set-up to assess the viscoelasticity at several time points in the same animal during the formation of cartilage would be a great innovation to address these issues.

## CONCLUSION

We have shown that autologous elastic chondrocytes represent an interesting cell-based approach for mid- or long-term injection laryngoplasty in the future. We have further shown mature cartilage formation *in vivo* in the larynx of New Zealand White rabbits but have faced some difficulties in regard to the shape and formation of the neo-cartilage and the extrusion of neo-cartilage outside the laryngeal box. Nevertheless, an autologous approach to minimize foreign body and inflammatory reactions with a cell source that is easy to reach and process, such as auricular cartilage, is worth considering; further research is, therefore, needed.

## ACKNOWLEDGMENTS

Open Access funding enabled and organized by ProjektDEAL.

## BIBLIOGRAPHY

1. Van Doren M, Faudoa E, Carroll TL. Treatment of patients with vocal fold atrophy and comorbid essential voice tremor: long-term injection augmentation outcomes after successful diagnostic vocal fold injection augmentation. *J Voice* 2018;34:471–476.
2. Bruennings W. Über eine neue behandlungsmethode der rekurrensschlammung. *Ver Deutsch Laryng* 1911;18:93–151.
3. Misono S, Merati AL. Evidence-based practice: evaluation and management of unilateral vocal fold paralysis. *Otolaryngol Clin North Am* 2012;45:1083–1108.
4. Ptok M, Strack D. Voice exercise therapy versus electrostimulation therapy inpatients with unilateral vocal fold paralysis. *HNO* 2005;53:1092–1097.



5. Reiter R, Hoffmann TK, Rotter N, Pickhard A, Scheithauer MO, Brosch S. Etiology, diagnosis, differential diagnosis and therapy of vocal fold paralysis. *Laryngorhinotologie* 2014;93:161–173.
6. Reiter R, Pickhard A, Smith E, et al. Vocal cord paralysis—analysis of a cohort of 400 patients. *Laryngorhinotologie* 2015;94:91–96. <https://doi.org/10.1055/s-0034-1370927>.
7. Jeannon JP, Orabi AA, Bruch GA, Abdalsalam HA, Simo R. Diagnosis of recurrent laryngeal nerve palsy after thyroidectomy: a systematic review. *Int J Clin Pract* 2009;63:624–629.
8. Hartl DM, Travagli JP, Lebouleux S, Baudin E, Brasnu DF, Schlumberger M. Clinical review: current concepts in the management of unilateral recurrent laryngeal nerve paralysis after thyroid surgery. *J Clin Endocrinol Metab* 2005;90:3084–3088.
9. Sittel C, Plinkert PK. Vocal fold augmentation. *HNO* 2005;53:6–10.
10. Reiter R, Brosch S. Laryngoplasty with hyaluronic acid in patients with unilateral vocal fold paralysis. *J Voice* 2012;26:785–791.
11. Hertegård S, Hallén L, Laurent C, et al. Cross-linked hyaluronan used as augmentation substance for treatment of glottal insufficiency: safety aspects and vocal fold function. *Laryngoscope* 2002;112:2211–2219.
12. Hertegård S, Hallén L, Laurent C, et al. Cross-linked hyaluronan versus collagen for injection treatment of glottal insufficiency: 2-year follow-up. *Acta Otolaryngol* 2004;124:1208–1214.
13. Rosen CA, Gartner-Schmidt J, Casiano R, et al. Vocal fold augmentation with calcium hydroxylapatite: twelve-month report. *Laryngoscope* 2009;119:1033–1041.
14. Remacle M, Lawson G. Results with collagen injection into the vocal folds for medialization. *Curr Opin Otolaryngol Head Neck Surg* 2007;15:148–152.
15. Laccourreye O, Papon JF, Kania R, Crevier-Buchman L, Brasnu D, Hans S. Intracordal injection of autologous fat in patients with unilateral laryngeal nerve paralysis: long-term results from the patient's perspective. *Laryngoscope* 2003;113:541–545.
16. Hartl DM, Hans S, Crevier-Buchman L, Vaissiere J, Brasnu DF. Long-term acoustic comparison of thyroplasty versus autologous fat injection. *Ann Otol Rhinol Laryngol* 2009;118:827–832.
17. Kwon TK, Buckmire R. Injection laryngoplasty for management of unilateral vocal fold paralysis. *Curr Opin Otolaryngol Head Neck Surg* 2004;12:538–542.
18. Nishio N, Fujimoto Y, Hiramatsu M, et al. Computed tomographic assessment of autologous fat injection augmentation for vocal fold paralysis. *Laryngoscope Investig Otolaryngol* 2017;2:459–465.
19. Mallur PS, Rosen CA. Vocal fold injection: review of indications, techniques, and materials for augmentation. *Clin Exp Otorhinolaryngol* 2010;3:177–182.
20. Walimbe T, Panitch A, Sivasankar PM. A review of hyaluronic acid and hyaluronic acid-based hydrogels for vocal fold tissue engineering. *J Voice* 2017;31:416–423.
21. van de Breevaart Bravenboer J, In der Maur CD, Bos PK, et al. Improved cartilage integration and interfacial strength after enzymatic treatment in a cartilage transplantation model. *Arthritis Res Ther* 2004;6:R469–R476.
22. Brunk CF, Jones KC, James TW. Assay for nanogram quantities of DNA in cellular homogenates. *Anal Biochem* 1979;92:497–500.
23. Burck H.-C.; 6th ed. Stuttgart, NY: Georg Thieme Verlag; 1988. <https://www.springer.com/de/book/9783827422545>
24. Romeis B. In: Welsch U, ed. *Mikroskopische Technik*. 18th ed. Heidelberg: Spektrum Akademischer Verlag; 2010.
25. Mohammed H, Masterson L, Gendy S, Nassif R. Outpatient-based injection laryngoplasty for the management of unilateral vocal fold paralysis – clinical outcomes from a UK centre. *Clin Otolaryngol* 2016;41:341–346.
26. Vasconcelos SJ, Leão RA, Bernardino-Araújo S, Lira MM, Tsuji DH. Effect of sugarcane biopolymer in vocal fold of rabbits. Comparative study with calcium hydroxyapatite. *Acta Cir Bras* 2015;30:186–193.
27. Liu RF, Kuo TT, Chao YY, Huang YH. Alopecia with foreign body granulomas induced by Radiessse injection: a case report. *J Cosmet Laser Ther* 2018;20:462–464.
28. Gulka CP, Brown JE, Giordano JEM, et al. A novel silk-based vocal fold augmentation material: 6-month evaluation in a canine model. *Laryngoscope* 2019;129:1856–1862.
29. Kimura M, Mau T, Chan RW. Viscoelastic properties of phonosurgical biomaterials at phonatory frequencies. *Laryngoscope* 2010;120:764–768.
30. McCulloch TM, Andrews BT, Hoffman HT, Graham SM, Karnell MP, Minnick C. Long-term follow-up of fat injection laryngoplasty for unilateral vocal cord paralysis. *Laryngoscope* 2002;112:1235–1238.
31. Mikaelian DO, Lowry LD, Sataloff RT. Lipoinjection for unilateral vocal cord paralysis. *Laryngoscope* 1991;101:465–468.
32. Kinnari TJ, Pietarinen P, Geneid A. Vocal fold augmentation under local anaesthesia using autologous fascia. *Clin Otolaryngol* 2018;43:989–991.
33. Brown JE, Gulka CP, Giordano JEM, Montero MP, Hoang A, Carroll TL. Injectable silk protein microparticle-based fillers: a novel material for potential use in Glottic insufficiency. *J Voice* 2019;33:773–780.
34. Lee BJ, Wang SG, Goh EK, Chon KM, Lee CH, Lorenz RR. Histologic evaluation of intracordal autologous cartilage injection in the paralyzed canine vocal fold at two and three years. *Otolaryngol Head Neck Surg* 2006;134:627–630.
35. Lim YS, Lee YS, Lee JC, et al. Intracordal auricular cartilage injection for unilateral vocal fold paralysis. *J Biomed Mater Res B Appl Biomater* 2015;103:47–51.
36. Hinckel BB, Gomoll AH. Autologous chondrocytes and next-generation matrix-based autologous chondrocyte implantation. *Clin Sports Med* 2017;36:525–548.
37. Peterson L, Vasiliadis HS, Brittberg M, Lindahl A. Autologous chondrocyte implantation: a long-term follow-up. *Am J Sports Med* 2010;38:1117–1124.
38. Brittberg M. Autologous chondrocyte implantation—technique and long-term follow-up. *Injury* 2008;39 Suppl 1:S40–S49.
39. Bianchi VJ, Lee A, Anderson J, et al. Redifferentiated chondrocytes in fibrin gel for the repair of articular cartilage lesions. *Am J Sports Med* 2019;47:2348–2359.
40. Dominguez LM, Tibbetts KM, Simpson CB. Inflammatory reaction to hyaluronic acid: a newly described complication in vocal fold augmentation. *Laryngoscope* 2017;127:445–449.
41. Chung KL, Convery C, Ejikeme I, Ghanem AM. A systematic review of the literature of delayed inflammatory reactions after hyaluronic acid filler injection to estimate the incidence of delayed type hypersensitivity reaction. *Aesthet Surg J* 2020;40:NP286–NP300.
42. Lucey P, Goldberg DJ. Complications of collagen fillers. *Facial Plast Surg* 2014;30:615–622.
43. Moulouguet I, Arnaud E, Bui P, Plantier F. Foreign body reaction to Radiessse: 2 cases. *Am J Dermatopathol* 2013;35:e37–e40.
44. Tanna N, Zalkind D, Glade RS, Bielamowicz SA. Foreign body reaction to calcium hydroxylapatite vocal fold augmentation. *Arch Otolaryngol Head Neck Surg* 2006;132:1379–1382.
45. Eyrich D, Göpferich A, Blunk T. Fibrin in tissue engineering. *Adv Exp Med Biol* 2006;585:379–392.
46. Kirilak Y, Pavlos NJ, Willers CR, et al. Fibrin sealant promotes migration and proliferation of human articular chondrocytes: possible involvement of thrombin and protease-activated receptors. *Int J Mol Med* 2006;17:551–558.
47. Eyrich D, Brandl F, Appel B, et al. Long-term stable fibrin gels for cartilage engineering. *Biomaterials* 2007;28:55–65.
48. Skodacek D, Arnold U, Storck K, Perez Alvarez C, Ratzinger S, Staudenmaier R. Chondrocytes suspended in modified fibrin glue for vocal fold augmentation: an in vitro study in a porcine larynx model. *Head Neck* 2012;34:667–673.
49. Dahlqvist A, Gärskog O, Laurent C, Hertegård S, Ambrosio L, Borzacchiello A. Viscoelasticity of rabbit vocal folds after injection augmentation. *Laryngoscope* 2004;114:138–142.
50. Borzacchiello A, Mayol L, Gärskog O, Dahlqvist A, Ambrosio L. Evaluation of injection augmentation treatment of hyaluronic acid based materials on rabbit vocal folds viscoelasticity. *J Mater Sci Mater Med* 2005;16:553–557.
51. Hertegård S, Dahlqvist A, Laurent C, Borzacchiello A, Ambrosio L. Viscoelastic properties of rabbit vocal folds after augmentation. *Otolaryngol Head Neck Surg* 2003;128:401–406.
52. Lee BJ, Wang SG, Goh EK, Chon KM, Lee CH. Intracordal injection of autologous auricular cartilage in the paralyzed canine vocal fold. *Otolaryngol Head Neck Surg* 2004;131:34–43.
53. Lee KE, Jee HG, Kim HY, Park WS, Park SH, Youn YK. Development of a canine model for recurrent laryngeal injury by harmonic scalpel. *Lab Anim Res* 2012;28:223–228.
54. Cakmak O, Babakurban ST, Akkuzu HG, et al. Injectable tissue-engineered cartilage using commercially available fibrin glue. *Laryngoscope* 2013;123:2986–2992.
55. Moon IH, Park KN, Kim HK, Lee S. Utility and safety of commercially available injection laryngoplasty materials in a rabbit model. *J Voice* 2015;29:125–128.
56. Bartlett RS, Thibeault SL, Prestwich GD. Therapeutic potential of gel-based injectables for vocal fold regeneration. *Biomed Mater* 2012;7:024103.
57. Hong SJ, Lee SH, Jin SM, et al. Plasma gel as a new augmentation material for injection laryngoplasty in rabbit model: histologic analysis. *Otolaryngol Head Neck Surg* 2013;149:596–602.
58. Lee JH, Kim DW, Kim EN, et al. Evaluation of the poly(lactic-co-glycolic acid)/pluronic F127 for injection laryngoplasty in rabbits. *Otolaryngol Head Neck Surg* 2014;151:830–835.
59. Ikeda A, Shiotani A, Mori Y, et al. Suitability of calcium phosphate cement for injection laryngoplasty in rabbits. *ORL J Otorhinolaryngol Relat Spec* 2006;68:103–109.
60. Mau T, Courcy MS. Influence of gender and injection site on vocal fold augmentation. *Otolaryngol Head Neck Surg* 2008;138:221–225.
61. Mau T, Brewer JM, Gatzert ST, Courcy MS. Three-dimensional conformation of the injected bolus in vocal fold injections in a cadaver model. *Otolaryngol Head Neck Surg* 2011;144:552–557.
62. Pearson JJ, Ortiz AS, Montelongo S, Simpson CB, Guda T, Dion GR. Quantification of injection force mechanics during injection laryngoplasty. *Laryngoscope* 2019;129:1060–1066.